

Skeletal deformities in wild and farmed cleaner fish species used in Atlantic salmon Salmo salar aquaculture

Per Gunnar Fjelldal¹ Angelico Madaro² | Malthe Hvas¹ | Lars Helge Stien¹ | Frode Oppedal¹ | Thomas WK Fraser¹

¹Matre Research Station, Institute of Marine Research, Matredal, Norway

²Institute of Marine Research, Bergen, Norway

Correspondence

Per Gunnar Fjelldal, Matre Research Station, Institute of Marine Research. Havforskningsinstituttet Matre, Matre 5, 5984 Matredal, Norway. Email: pergf@hi.no

Funding information

This study was funded by the Institute of Marine Research (internal project 'Overvåking velferd', no. 14930, project leader Lars Helge Stien).

Abstract

As a first attempt to assess bone health in cleaner fish production, wild and cultured ballan wrasse Labrus bergylta and lumpfish Cyclopterus lumpus were examined by radiology. In C. lumpus, wild fish (57%) had more vertebra deformities (≥1 deformed vertebrae) than cultured fish (2-16%). One wild C. lumpus had lordosis and another was missing the tail fin. In L. bergylta, wild fish (11%) had fewer vertebra deformities than cultured individuals (78-91%). Among the cultured L. bergylta, 17-53% of the fish had severe vertebra deformities (≥6 deformed vertebrae) with two predominate sites of location, one between vertebra 4 and 10 (S1) in the trunk, and one between 19 and 26 (S2) in the tail. Fusions dominated S1, while compressions dominated S2. Although wild L. bergylta had a low vertebra deformity level, 83% had calluses and 14% had fractures in haemal/neural spines and/or ribs. The site-specific appearance and pathology of fracture and callus in wild L. bergylta suggests these are induced by chronic mechanical stress, and a possible pathogenesis for fish hyperostosis is presented based on this notion. In conclusion, good bone health was documented in cultured C. lumpus, but cultured L. bergylta suffered poor bone health. How this affects survival, growth, swimming abilities and welfare in cultured wrasse should be further investigated.

Significance Statement: Skeletal deformities were studied in ballan wrasse and lumpfish of both wild and cultured origin for the first time to identify potential welfare issues when deploying them as cleaner fish in salmon sea cages. While cultured lumpfish showed good bone health, cultured wrasse had a high occurrence of vertebra deformities, which is expected to impact lice eating efficiency and animal welfare negatively. These deformities are most likely induced early in development.

KEYWORDS

Ballan wrasse Labrus bergylta, fish welfare, lumpfish Cylopterus lumpus, osteomas, salmon louse Lepeophtheirus salmonis, vertebral column

This is an open access article under the terms of the Creative Commons Attribution License, which permits use, distribution and reproduction in any medium, provided the original work is properly cited.

© 2020 The Authors. Journal of Fish Biology published by John Wiley & Sons Ltd on behalf of The Fisheries Society of the British Isles.

Infestation by the sea lice Lepeophtheirus salmonis K. 1837 and to lesser extent Caligus elongatus N. 1832 are major challenges in sea cage based aquaculture of salmonids in the northern hemisphere while species such as Caligus teres W. 1905 and C. rogercresseyi B. & B. 2000 pester the southern hemisphere (Costello, 2009; Abolofia et al., 2017; Brooker et al., 2018). To control sea lice levels on farmed Salmo salar, chemical, mechanical and thermal treatments are currently in use (Overton et al., 2018), while technological solutions to minimize risks of infestations are emerging (Stien et al., 2018). However, as an alternative to other delousing methods, deployment of cleaner fish (Bjordal, 1990) in sea cages is growing in popularity as they have been found to efficiently remove L. salmonis from S. salar (Imsland et al., 2018a; Leclercq et al., 2014; Liu & Bjelland, 2014). The number of cleaner fish deployed has therefore increased drastically in recent years from fewer than 2 million fish in 2008 to more than 50 million fish in 2017 in Norway alone (Norwegian Directorate of Fisheries, 2018). Ballan wrasse Labrus bergylta A. 1767 (Skiftesvik et al., 2013) and lumpfish Cyclopterus lumpus L. 1758 (Powell et al., 2018) are the most commonly used species. Initially, only wild wrasse species were deployed (Gonzalez & de Boer, 2017; Treasurer, 2002), but cultured L. bergylta (Skiftesvik et al., 2013) and C. lumpus (Imsland et al., 2014a) are now widely used.

When cleaner fish are used in Atlantic salmon sea-cage aquaculture, they must cope with strong tidal currents and hunt sea lice on the constantly swimming salmon. For this purpose, they rely on an anatomically functional vertebral column. Deformities in this structure may compromise swimming ability (Basaran *et al.*, 2007; Powell *et al.*, 2009). Since both *L. bergylta* and *C. lumpus* are new species in aquaculture (*e.g.*, Powell *et al.*, 2018), fundamental health aspects such as skeletal development and deformities have not yet been studied. Skeletal deformities are known to develop in both cultured and wild fish, but the occurrence is generally higher in cultured compared to wild fish (Boglione *et al.*, 2001; Fjelldal *et al.*, 2009a).

The teleost vertebral column is built up of amphicoelous (hourglass shaped) vertebrae that are separated by notochordal tissue, where trunkal vertebrae are rib bearing in contrast to caudal vertebrae that have haemal arches and spines (Ford, 1937). Both trunkal and caudal vertebra have neural arches and spines. The most common vertebra body deformities are compressions (Witten et al., 2005), fusions and cases where two or more adjacent vertebra fuse and remodel in to a "normal" enlarged vertebra (Witten et al., 2006). In compressed vertebrae, the prefect hourglass-shaped biconoid amphicoelous core is malformed, giving the vertebra an anterior-posterior compressed phenotype (Berg et al., 2006; Witten et al., 2005). Fusion normally occurs secondary to compression (Witten et al., 2006). In cultured S. salar, reduced growth has been observed when more than 15% of their vertebra bodies are deformed (Hansen et al., 2010). Growth performance is a key indicator of animal welfare (EFSA, 2008), and a deformity level that affects growth can therefore be considered severe. In addition to the deformities of the vertebral bodies, the whole vertebral column can curve, and lordosis, scoliosis and kyphosis have all been reported in fish (Witten *et al.*, 2009). Moreover, dorsoventral shifts or reduced intervertebral spaces may occur between normal adjacent vertebra (Witten *et al.*, 2009). Pathologies may also occur in ribs, haemal and neural spines, and pterigophores. The bone in these structures can swell to form large calcified calluses. This condition has been reported in several species and is termed fish hyperostosis (Smith-Vaniz *et al.*, 1995). In addition, Fjelldal *et al.* (2018) reported fractures in neural and haemal spines of Atlantic cod *Gadus morhua* L. 1758.

The purpose of the present study was to assess the occurrence, severity and types of pathologies in the vertebral column of *L. bergylta* and *C. lumpus*, the two most commonly used cleaner fish in salmon aquaculture. This was achieved by radiological examination. Fish from both cultured and wild origins were analysed to allow us to define an acceptable baseline of vertebral column deformity.

2 | MATERIAL AND METHODS

All experiments were conducted in accordance with the laws and regulations of the Norwegian Regulation on Animal Experimentation 1996.

2.1 | Fish material

The number of individuals, size and origin for the different fish groups are summarized in Tables 1 and 2. Wild *L. bergylta* (Ballan Wild) and *C. lumpus* (Lump Wild) were purchased from a local fisherman. The fish were caught by standing nets at 20–50 m depth in Masfjorden, Norway, and kept frozen until defrosting and radiology.

Cultured L. bergylta were randomly sampled from a stock produced at the Austevoll Research Station, Institute of Marine Research (Ballan IMR). These had been raised from brood stock at the same facility. Three different groups of cultured L. bergylta were also collected from one commercial producer. These were transported to IMR from the commercial producer MOWI Norway, cleaner fish department, sites Rong and Sykkulven. One commercially cultured L. bergylta group was kept in holding tanks at the IMR Matre Research Station for 4-16 weeks before sampling (Ballan Com 1). The two other commercially cultured L. bergylta groups were sampled at transfer to sea cages at the Matre Research Station (Ballan Com 2A and Ballan Com 3A) and after 3 months in cages (Ballan Com 2B and Ballan Com 3B). Ballan Com 1, 2 and 3, and Ballan IMR were all from different year classes. Cultured C. lumpus were collected from the Matre Research Station on three occasions: (i) C. lumpus sampled from indoor tanks (Lump IMR 1), (ii) C. lumpus from another production batch that were sampled before transfer to sea cages (Lump IMR 2A), and (iii) the same batch as (ii), but sampled after 3 months in sea cages (Lump IMR 2B). The IMR C. lumpus had been raised from brood stock onwards at the IMR Austevoll Research Station before transfer to the Matre Research Station. Cultured C. lumpus were also collected from three different commercial sea cage sites: Lump Com 1, Lump Com

TABLE 1 Prevalence (%) of different types of vertebral column deformities in wild and cultured ballan wrasse

Group	N	Length (mm)	≥1 def v (%)	≥6 def v (%)	C v (%)	F&C v (%)	R v (%)	Other (%)	≥1 callus (%)	≥1 swollen (%)	≥1 fracture (%)	≥1 deviation (%)
Ballan Wild	92	387 (230–460)	11	1	33.3	13.3	53.3	0.0	83	60	14	35
Ballan IMR	51	79 (50–102)	78	37	47.2	21.0	8.9	22.2	2	0	0	0
Ballan Com 1	45	250 (226–286)	89	53	70.4	15.0	1.5	13.1	47	27	22	0
Ballan Com 2A	22	106 (77–130)	91	41	77.6	17.8	1.9	2.8	0	0	0	0
Ballan Com 2B	173	3 133 (89-160)	81	34	77.2	14.2	4.1	4.5	1	0	0	1
Ballan Com 3A	12	172 (164–183)	83	17	47.1	39.2	11.8	2.0	8	0	0	0
Ballan Com 3B	68	181 (156–216)	82	38	60.6	23.7	10.6	5.0	10	4	1	0

Note. N, number of individuals examined. Length numbers in brackets are minimum and maximum lengths. def v, deformed vertebrae; C v, compressed vertebrae; F&C v, fused and compressed vertebrae; R v, remodelled vertebrae. Other includes vertically shifted vertebrae and vertebrae with decreased intervertebral space. The four latter categories represent the percentage of individuals with ≥ 1 callused, swollen or fractured neural/haemal spine and/or rib, and with different types of deviations in the ribs. ' ≥ 1 def v', ' ≥ 6 def v', ' ≥ 1 callus', ' ≥ 1 swollen', ' ≥ 1 fracture' and ' ≥ 1 deviation' are percentages of individuals with each condition. 'C v', 'F&C v' and 'R v' are percentages of deformed vertebrae with each condition.

TABLE 2 Prevalence (%) of different types of vertebral column deformities in wild and cultured lumpfish

Group	N	Length (mm)	≥1 def v (%)	≥5 def v (%)	C v (%)	F&C v (%)	R v (%)	VS v (%)	RIS (%)	EL v (%)
Lump Wild	30	400(290-450)	57	23	13	27	21	23	16	0
Lump IMR 1	80	199(140-244)	16	3	29	18	50	0	3	0
Lump IMR 2A	129	122 (99–139)	2	2	0	0	0	0	71	29
Lump IMR 2B	105	130 (92–164)	2	0	0	0	0	33	67	0
Lump Com 1	47	107 (68–142)	4	0	67	0	0	33	0	0
Lump Com 2	41	110 (86–138)	12	0	21	58	21	0	0	0
Lump Com 3	36	126 (97–156)	11	0	38	0	50	12	0	0

Note. N, number of individuals examined. Length numbers in brackets are minimum and maximum lengths. def v, deformed vertebrae; C v, compressed vertebrae; F&C v, fused and compressed vertebrae; R v, remodelled vertebrae; VS v, vertically shifted vertebrae; RIS, reduced intervertebral space; EL, elongated vertebrae. ' ≥ 1 def v' and ' ≥ 5 def v' are percentages of individuals with each condition. 'C v', 'F&C v', 'R v', 'VS v' and 'RIS' are percentages of deformed vertebrae with each condition.

2 and Lump Com 3. These were all from different *C. lumpus* production sites. Lump IMR 1 was from a different year class than Lump IMR 2, and Lump Com 1, 2 and 3.

2.2 | Radiology

Fish were radiographed with a Direct Radiology System (Canon CXDI-410C Wireless, CANON INC., Kawasaki, Japan) using a portable X-ray unit (Portable X-ray Unit Hiray Plus, Model Porta 100 HF, JOB Corporation, Yokohama, Japan) at 88 cm distance with 40 kV and 10 mAs. *L. bergylta* and *C. lumpus* were first radiographed as whole fish, then the *C. lumpus* were filleted for a second round of radiography to get better radiographs of their vertebral columns (*C. lumpus* skin contains spines that are relatively radiodense and obstruct the vertebra). Each fish was evaluated for different types of vertebra deformities (Witten *et al.*, 2009) and type and location were recorded. The deformities were categorized into six main categories: compression (type 2, 3, 4, 5; Witten *et al.*, 2009), fusion (6, 8), remodelling (type 7), vertical shift (type 17), reduced intervertebral space (type 1) and lordosis (type 14). Additionally, the pterigophores, ribs, and neural and haemal arches and spines were assessed for fractures and calluses (Fjelldal et al., 2018).

2.3 | Calculations

For the percentage of deformed fish within a population, we present data on those with ≥ 1 deformed vertebra in both species, and we considered those with ≥ 5 and ≥ 6 to be more severely deformed fish in *C. lumpus* and *L. bergylta*, respectively, as previous work in *S. salar* demonstrated that individual fish with $\geq 15\%$ radiologically deformed vertebra show a decrease in growth (Hansen *et al.*, 2010). In the present material, *L. bergylta* had 36 or 37 vertebrae and *C. lumpus* 27 or 28.

3 | RESULTS

3.1 | L. bergylta

The prevalence of vertebra pathologies in wild *L. bergylta* was 11% with only 1% with ≥ 6 deformed vertebra (Table 1). The most

prominent pathology was two vertebra that had fused and remodelled into a single vertebra with a normal X shape (type 7 in Witten et al., 2009; Table 1 and Figure 1a). In contrast, the prevalence of calluses was 83% (Table 1) and located in three regions: in the neural spines 19 to 26 (Figure 1c,g), in the haemal spines nos. 21 to 29 (Figure 1g) and along the ribs 5 to 15 (Figure 1b,g). Calluses on anal fin pterigophores and tail fin lepidotrichs were also observed (Figure 1a). Up to four calluses could be observed on one neural spine (Figure 1d). Calluses had one of two phenotypes, either those with reduced radiodensity in the centre (Figure 1d or those with a consistent radiodensity throughout the entire structure (Figure 1e). Some haemal and neural spines were entirely swollen throughout, from the base to the tip. This "swollen" spine phenotype (Figure 1c) co-occurred in the same regions as the calluses. We observed fractures in both the ribs and the neural spines, although these occurred sporadically between vertebra 2 and 22 (Figure 1b). Finally, wild L. bergylta often had ribs that deviated from relatively straight structures to become curled and/or show prominent wiggles towards the tip (Figure 1b). Some ribs also lacked radiodensity within certain regions (Figure 1b). Abnormalities in the tail fin were readily observed, but not quantified

(Figure 1a). Of note, wild fish often had large calciferous masses passing through the intestinal system (Figure 1f).

In cultured *L*. bergylta, the prevalence of fish with ≥ 1 deformed vertebra was 7- to 8-fold higher than in wild L. bergylta, whereas the prevalence of severely affected fish with ≥6 deformed vertebra was 17- to 58-fold higher (Table 1). Vertebra deformities predominantly consisted of compressed and/or fused vertebra, whereas remodelled vertebra had a low prevalence (Table 1). The predominate regions for vertebra deformities in cultured L. bergylta were between vertebrae 4 and 10, and between 19 and 26 (Figure 2d). Fusions in which the inflicted vertebra were not remodelled with a typical X shape (types 6 and 8 in Witten et al., 2009) dominated the cranial deformity region (Figure 2a,b,d), whereas vertebra with one-sided compressions, internal dorsal or ventral shifts, or homogenous compression, or those vertebra that were vertically shifted dominated the caudal deformity region (Figure 2a,c,d). Calluses, swelling or fractures in the spines or ribs were generally less prevalent than in wild fish, and only one farmed fish showed curled or wiggly ribs (Table 1). Other notable observations include one fish with a neural spine fused to a dorsal fin pterigophore (Figure 2e), one fish with a split neural spine, giving the spine a "pitchfork" phenotype (Figure 2f),

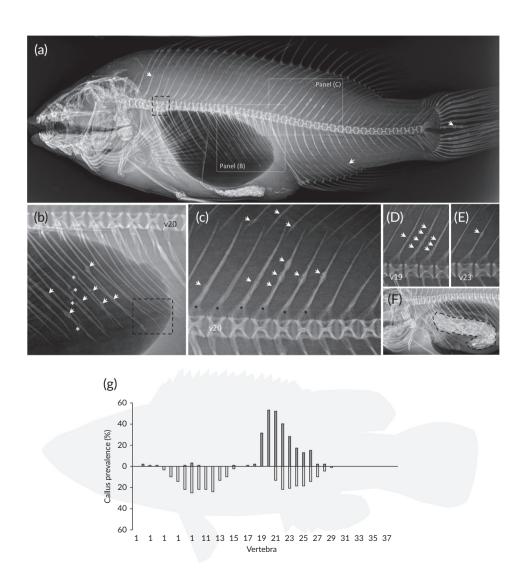

FIGURE 1 Skeletal pathologies in wild ballan wrasse, lateral radiographs. (a) Whole skeleton. White arrowheads indicate a callus in neural spine 3, a callus in an anal fin pterigophore and a callus within a tail fin lepidotrich. Note that not all calluses are highlighted for clarity. Within the dashed black outline, vertebrae 5 and 6 have fused and remodelled to form a single vertebra (type 7 in Witten et al., 2009). (b) White asterisks indicate fractures and the dashed black outline highlights "wiggly" ribs, some are curled at the tip. White arrowheads indicate a callus. (c) White arrowheads indicate the numerous calluses observed in neural spines and pterigophores, whereas black stars highlight "swollen" neural spines. (d) White arrowheads indicate neural spine calluses lacking consistent radiodensity. (e) The white arrowhead indicates a neural spine callus with relatively consistent radiodensity. (f) The dashed black outline indicates a large calciferous mass within the intestinal system. (g) The prevalence of neural/haemal spines or ribs with callus formations within the entire population

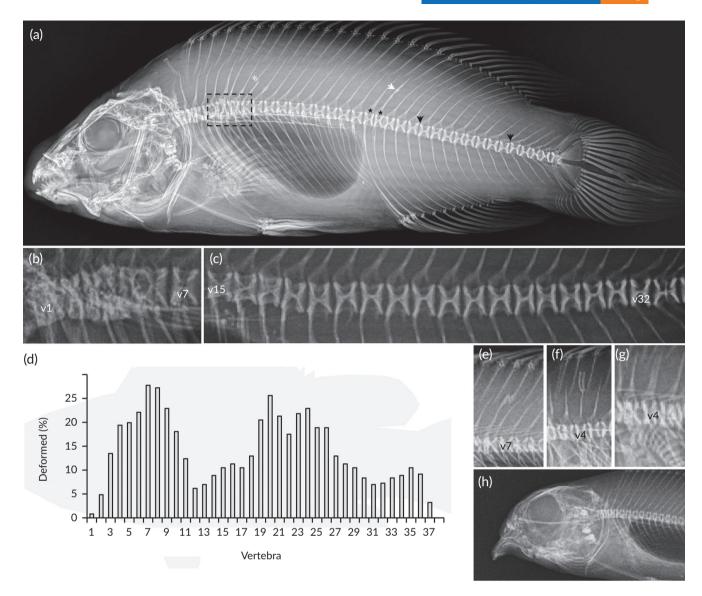

FIGURE 2 Skeletal pathologies in farmed ballan wrasse, lateral radiographs. (a) Whole skeleton. The white arrowhead indicates a "swollen" neural spine with calluses. The white asterisk represents a fracture within a neural spine. The dashed black outline indicates a fusion centre with compressed and fused vertebra (type 8 in Witten *et al.*, 2009). The black arrowheads indicate vertical shifts between adjacent vertebrae (type 17 in Witten *et al.*, 2009). The black stars show vertebrae with one-sided compression (type 5 in Witten *et al.*, 2009). (b) Fusion centre with compressed and fused vertebrae in the cranial trunk. (c) Multiple compressed vertebrae along the tail region of the vertebral column. Note also that vertebrae 33 and 34 have fused and remodelled into a single vertebra. (d) The prevalence of vertebra deformities along the vertebral column in farmed wrasse. The data were pooled for all populations of farmed fish. (e) A neural spine fused with a pterigophore. (f) A neural spine that is split towards the end, resulting in a "pitchfork" phenotype. (g) A vertebra with two neural spines, but only one pair of ribs. (h) Lower jaw deformity

one fish with one vertebra that had two neural spines, but only one pair of ribs (Figure 2g), one fish with a lower jaw deformity (Figure 2h), and one fish with a short opercula (not shown).

3.2 | C. lumpus

The prevalence of wild *C. lumpus* with vertebra deformities was 57%, with 23% having \geq 6 deformed vertebrae (Table 2). The most prominent deformity types (Table 2) were compressed and fused vertebra (Figure 3b), vertically shifted vertebra (Figure 3c), and two/three

vertebra fused and remodelled into one (Figure 3d). One wild fish had lordosis, but with no external phenotype (Figure 3b). Vertebra deformities were most apparent around vertebra 10–11, but there was an even distribution of deformities along the vertebral column (Figure 3f). Other observations include one wild fish missing its entire tail and ural part of the vertebral column (Figure 3e), whereas another was missing half the tail fin (not shown). In both cases, the skin had completely healed, suggesting the fish had lived for some time with these conditions.

Farmed C. *lumpus* had substantially lower prevalences of deformed fish compared to their wild counterparts, with a 4–11-fold decrease in those with \geq 1 deformed vertebra (Table 2). In general, vertebra

compressions without fusion were the most common deformity type, along with vertebra that had fused and successfully remodelled (Table 2).

4 | DISCUSSION

There are several studies on behaviour (Imsland et al., 2014b, 2018b; Leclercq et al., 2018), growth and cataract formation (Imsland et al., 2018c), temperature effects and swimming capabilities (Hvas et al., 2018; Yuen et al., 2019), stress physiology (Hvas et al., 2018; Jorgensen et al., 2017; Piccinetti et al., 2017), and diseases (Alarcon et al., 2016; Ruane et al., 2018; Treasurer, 2012) in cleaner fish, but this is the first attempt to assess and compare the incidence of bone pathologies between wild and cultured L. bergylta and C. lumpus. Screening different production batches of cultured fish and wild fish showed low and high vertebra deformity rates in cultured C. lumpus and L. bergylta, respectively, while among wild fish, C. lumpus had more deformities compared to L. bergylta. Furthermore, to our surprise, wild L. bergylta had a high occurrence of neural/haemal spine and rib pathologies, and lack of tail fin and lordosis were recorded in wild C. lumpus. The present study presents baseline data on occurrence and type of vertebral column deformities in L. bergylta and C. lumpus.

4.1 | Wild C. *lumpus* can survive with severe vertebra deformities

In the presently studied wild fish, the L. bergylta had a vertebra deformity rate of 12% and C. lumpus 57%. Earlier records on vertebra deformity rate in wild fish have shown 3-43% in salmonids (Fraser et al., 2014; Gill & Fisk, 1966; Sambraus et al., 2014) and 6-33% in gadoids (Fjelldal et al., 2009a; Jawad et al., 2018; Wunder, 1971). Surveys on deformity rate in wild marine fish in Masfjorden, Norway, the area where the currently investigated wild L. bergylta and C. lumpus were collected, have shown 6% in G. morhua (Fielldal et al., 2009a) and 33% in haddock Melanogrammus aeglefinus L. 1758 (Jawad et al., 2018). Of the analysed wild C. lumpus, 23% were categorized as having severe vertebra deformities. One fish had severe lordosis, while another lacked the entire tail fin and the ural region of the vertebral column, but the remaining tail was completely healed. This shows that C. lumpus can survive in nature with severe deformities and handicaps. This may contribute to the high deformity rate observed in large adult wild C. lumpus. That some species can survive in nature without a tail fin (e.g., Tyler et al., 2014) probably reflects how much they depend on their caudal fin as a hydrofoil (Nursall, 1958) and their reliance on the dorsal, anal and pectoral fins for locomotion. Moreover, C. lumpus are sluggish fish that feed on larger planktonic organisms or benthic invertebrates (Davenport, 1985) and will therefore likely still be able to find food despite compromised swimming capabilities. In addition, owing to their globiform morphology, C. lumpus will have a limited number of natural predators once they reach larger sizes, which further helps explain how they can survive in nature with severe deformities.

4.2 | Swelling of specific bones in wild L. bergylta

Although the vertebra deformity rate in wild L. bergylta was low, 83% of the inspected fish had fractures and calluses in their ribs and/or neural and haemal spines. Recently, Fjelldal et al. (2018) described fracture and fracture repair in neural and haemal spines in G. morhua, where fractures healed normally by callus formation and remodelling back into a normal structure. Some of the studied L. bergylta had abundant callus formation, larger than the calluses reported by Fjelldal et al. (2018), but similar to those reported in M. aeglefinus (Jawad et al., 2018) and striped piggy Pomadasys stridens F. 1775 (Jawad, 2013). Why bone fracture and calluses occur in ribs and neural and haemal spines in wild fish is unclear. However, as these pathologies were site specific this could give an indication as to their cause. For instance, in neural and haemal spines, calluses occurred in the anterior tail region of the vertebral column. This region has high mechanical loading imposed by the swimming musculature and flexion of the vertebral column, which may indicate stress fractures as being the root cause. For example, human rowers are known to develop site-specific stress fractures in ribs due to mechanical stress (McDonnell et al., 2011). In L. bergylta, the ribs are not expected to suffer from mechanical loading during swimming, but may suffer from repetitive loading due to food ingestion. We observed abundant calcified masses in the stomachs of radiographed wild L. bergylta, presumably due to feeding on shellfish and echinoderms. Subsequently, these hard structures may repetitively load the ribs, inducing stress fracture. Under conditions of repetitive stress some rib fractures may not heal normally, and nonunions of muscular force stress-induced rib fractures occur in human athletes (Proffer et al., 1991). Suh et al. (2001) reported a hypertrophic nonunioned rib fracture with abundant callus formation and radiological appearance similar to that later found in haemal spine calluses in wild M. aeglefinus (Jawad et al., 2018) and in ribs, and haemal and neural spines of the currently inspected wild L. bergylta. Hence, in fish, the repetitive stress caused by body undulation during swimming and ingestion of large hard particles may cause site-specific chronic mechanical stress and stress fractures that develop into nonunions caused by impaired callus formation. Indeed, some wild L. bergylta had neural spines with fractures that were clearly displaced. Furthermore, calluses were only observed in wild L. bergylta and in the largest size class of cultured L. bergylta, which suggests that the risk of fractures and calluses is associated with later stages of development. Nevertheless, the reasons why presumed normal behaviour in a natural habitat may induce stress fractures in some fish species is perplexing and deserves to be studied further.

4.3 | Can stress fracture induce fish hyperostosis?

Resently, both Fjelldal *et al.* (2018) and Jawad *et al.* (2018) discussed a possible link between bone fracture and fish hyperostosis – swollen bone (Korschelt, 1940; Smith-Vaniz *et al.*, 1995). Fish hyperostosis has interested scientists for decades and has been identified in at least 22 families, among them extant or fossilized marine species, and

(a)

(b)

(c)

(d)

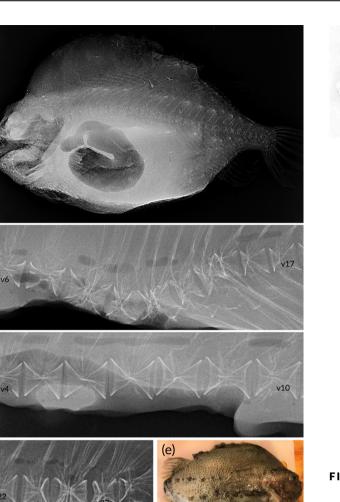

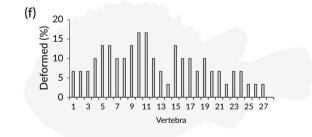

FIGURE 3 Skeletal pathologies in wild lumpfish. (a) Whole skeleton. Note the radiodense structures within the skin. (b) Lordosis was observed in one wild individual. This fish had multiple vertebral compressions and fusions. (c) Vertically shifted vertebrae. (d) Three vertebra that have fused together and remodelled into a single large vertebra. (e) A wild lumpfish of 2.2 kg that was missing the ural part of the vertebral column and the tail fin. The surface of the wound was completely healed. (f) The prevalence of deformed vertebrae along the vertebral column in wild lumpfish

shows a species-specific site of occurrence (Smith-Vaniz *et al.*, 1995; Smith-Vaniz & Carpenter, 2007). Indeed, the current study shows that the occurrence of haemal and neural spines that are entirely swollen or have fractures and calluses, with and without reduced radiodensity,

NAL OF **FISH** BIOLOGY

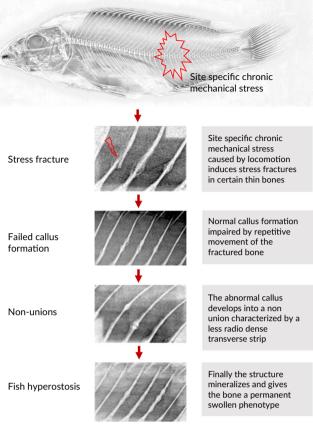

FIGURE 4 Proposed pathogenesis for fish hyperostosis

is highly site specific in *L. bergylta*. The current study sets a path for a plausible pathogenesis for site-specific hyperostosis development in fish: site-specific chronic mechanical stress \rightarrow stress fracture \rightarrow failed callus formation \rightarrow nonunions \rightarrow fish hyperostosis (Figure 4).

4.4 | Site-specific vertebra deformity in cultured L. bergylta and low deformity rate in cultured C. lumpus

At this stage, it is unclear why cultured *L. bergylta* have a high vertebra deformity rate. In fish vertebrae, the mineral content is important for structural integrity and mechanical strength (Fjelldal *et al.*, 2006; Hamilton *et al.*, 1981). As such, vertebrae with a low mineral content are soft and rubbery (Baeverfjord *et al.*, 1998) and can develop a compressed phenotype (Fjelldal *et al.*, 2007). Although all vertebrae along the vertebral column may have a low mineral content (Fjelldal *et al.*, 2006), mineralization-related deformity development is often site specific (Fjelldal *et al.*, 2009b), and may reflect where the mechanical loading imposed by the lateral musculature is largest and/or the ontological state at which the deformity is induced (reviewed in Fjelldal *et al.*, 2012a). Indeed, the current vertebra deformities in cultured *L. bergylta* were predominately located within two regions, between vertebra 4 and 10 (S1) and between vertebra 19 and 26 (S2).

7

Compressed vertebrae may ultimately fuse, caused by remodelling and mineralization of the ectopic cartilage that occupies the intervertebral space (Witten et al., 2006). Hence, S1 deformities were most probably older than the S2 deformities. Similarly, vertebra deformities in the trunk region of S. salar develop earlier in life than those in the caudal region (Grini et al., 2011). Deformity development is a relatively slow process, and there can be a substantial time gap between the deformity induction and development (Fjelldal et al., 2012b; Grini et al., 2011). Hence, the advanced vertebra deformities (S1 fusions) displayed by the smaller cultured L. bergylta (~8 g) in the current study show that induction occurred early in development. This is further supported by the present consistent deformity prevalence in cultured L. bergylta across all sizes or after periods in sea cages. In conclusion, the results show that the production methods used in L. bergylta aquaculture do not support normal vertebra development. As a first step, new studies should focus on early life bone development and mineralization in cultured L. bergylta to further understand the causal factor(s) for deformity development.

Considering that *C. lumpus* is a relative new species in aquaculture, the observed low deformity rate is surprising and reflects that the currently used production method supports normal bone development in this species. Looking at the radiographs, the vertebrae of both wild and cultured *C. lumpus* have a low radiodensity, opposite to *L. bergylta* where the radiodensity of the vertebrae is very high. This may reflect that there is a difference in vertebra bone mineral content between the species that may explain why *L. bergylta* seems to be prone to deformity development, while *C. lumpus* are not. However, the mineral content and morphology of vertebrae in wild *L. bergylta* and *C. lumpus* are unexplored. The link between nutrition and skeletal pathology in fish is clear (Baeverfjord *et al.*, 2019; Lall & Lewis-McCrea, 2007; Sugiura *et al.*, 2004), and if the species-specific dietary mineral requirement is not met, vertebrae bone mineralization is lower than normal, leading to deformity development (Fjelldal *et al.*, 2009b).

ACKNOWLEDGEMENT

We thank the staff at the IMR Matre Research Station for excellent assistance, the industry for supplying cultured cleaner fish, local fisherman Ingar Sandnes for supplying wild fish and finally an anonymous reviewer for supporting valid comments and suggestions that improved the manuscript.

CONTRIBUTIONS

All authors have read and approved the manuscript. P.G.F designed and completed the study and manuscript, undertook radiology and helped with data analysis. A.M., M.H. and F.O. supplied biological material and helped with manuscript preparation. L.H.S. was project leader, supplied funding and helped with manuscript preparation. T.W.K.F. had the original idea, undertook radiology and data analysis, and helped with manuscript preparation.

ORCID

Per Gunnar Fjelldal D https://orcid.org/0000-0001-9237-2706

REFERENCES

- Abolofia, J., Wilen, J. E., & Asche, F. (2017). The cost of lice: quantifying the impacts of parasitic sea lice on farmed salmon. *Marine Resource Economics*, 32, 329–349.
- Alarcon, M., Thoen, E., Poppe, T. T., Borno, G., Mohammad, S. N., & Hansen, H. (2016). Co-infection of Nucleospora cyclopteri (Microsporidia) and Kudoa islandica (Myxozoa) in farmed lumpfish, Cyclopterus lumpus L., in Norway: a case report. Journal of Fish Diseases, 39, 411–418.
- Baeverfjord, G., Asgard, T., & Shearer, K. D. (1998). Development and detection of phosphorus deficiency in Atlantic salmon, *Salmo salar* L., parr and post-smolts. *Aquaculture Nutrition*, 4, 1–11.
- Baeverfjord, G., Prabhu, P. A. J., Fjelldal, P. G., Albrektsen, S., Hatlen, B., Denstadli, V., ... Waagbø, R. (2019). Mineral nutrition and bone health in salmonids. *Reviews in Aquaculture*, 11, 740–765.
- Basaran, F., Ozbilgin, H., & Ozbilgin, Y. D. (2007). Effect of lordosis on the swimming performance of juvenile sea bass (*Dicentrarchus labrax* L.). *Aquaculture Research*, 38, 870–876.
- Berg, A., Rødseth, O. M., Tangerås, A., & Hansen, T. (2006). Time of vaccination influences development of adhesions, growth and spinal deformities in Atlantic salmon Salmo salar. Diseases of Aquatic Organisms, 69, 239–248.
- Bjordal, A. (1990). Sea lice infestation of farmed salmon: possible use of cleaner fish as an alternative method for delousing. *Canadian Journal* of Fisheries and Aquatic Sciences, 1761, 85–89.
- Boglione, C., Gagliardi, G., Scardi, M., & Cataudella, S. (2001). Skeletal descriptors and quality assessment in larvae and post-larvae of wildcaught and hatchery-reared gilthead sea bream (*Sparus aurata* L. 1758). Aquaculture, 192, 1–22.
- Brooker, A. J., Skern-Mauritzen, R., & Bron, J. E. (2018). Production, mortality, and infectivity of planktonic larval sea lice, *Lepeophtheirus salmonis* (Kroyer, 1837): current knowledge and implications for epidemiological modelling. *ICES Journal of Marine Science*, 75, 1214–1234.
- Costello, M. J. (2009). How sea lice from salmon farms may cause wild salmonid declines in Europe and North America and be a threat to fishes elsewhere. *Proceedings of the Royal Society B*, *276*, 3385–3394.
- Davenport, J. (1985). Synopsis of biological data on the lumpsucker (Cyclopterus lumpus Linnaeus, 1758). (FAO Fisheries Synopsis, No. 147)
- EFSA. (2008). Scientific report on animal welfare aspects of husbandry systems for farmed Atlantic salmon. EFSA Journal, 736, 1–122.
- Fjelldal, P. G., Lock, E. J., Grotmol, S., Totland, G. K., Nordgarden, U., Flik, G., & Hansen, T. (2006). Impact of smolt production strategy on vertebral growth and mineralisation during smoltification and the early seawater phase in Atlantic salmon (*Salmo salar*, L.). Aquaculture, 261, 715–728.
- Fjelldal, P. G., Nordgarden, U., & Hansen, T. (2007). The mineral content affects vertebral morphology in underyearling smolt of Atlantic salmon (Salmo salar L). Aquaculture, 270, 231–239.
- Fjelldal, P. G., van der Meeren, T., Jørstad, K. E., & Hansen, T. J. (2009a). A radiological study on vertebral deformities in cultured and wild Atlantic cod (*Gadus morhua*, L.). Aquaculture, 289, 6–12.
- Fjelldal, P. G., Hansen, T., Breck, O., Sandvik, R., Waagbø, R., Berg, A., & Ørnsrud, R. (2009b). Supplementation of dietary minerals during the early seawater phase increase vertebral strength and reduce the prevalence of vertebral deformities in fast-growing under-yearling Atlantic salmon (*Salmo salar L.*) smolt. *Aquaculture Nutrition*, 15, 366–378.
- Fjelldal, P. G., Hansen, T., Breck, O., Ørnsrud, R., Lock, E. J., Waagbø, R., ... Witten, P. E. (2012a). Vertebral deformities in farmed Atlantic salmon (*Salmo salar* L.) - etiology and pathology. *Journal of Applied Ichthyology*, 28, 433–440.
- Fjelldal, P. G., Hansen, T., & Albrektsen, S. (2012b). Inadequate phosphorus nutrition in juvenile Atlantic salmon has a negative effect on long-term bone health. *Aquaculture*, 334, 117–123.

urnal of **FISH**BIOLOGY

- Fjelldal, P. G., van der Meeren, T., Fraser, T. W. K., Sambraus, F., Jawad, L., & Hansen, T. J. (2018). Radiological changes during fracture and repair in neural and haemal spines of Atlantic cod (*Gadus morhua*). *Journal of Fish Diseases*, 41, 1871–1875.
- Ford, E. (1937). Vertebral variation in teleostean fishes. *Journal of the Marine Biological Association of the United Kingdom*, XXII, 1–57.
- Fraser, T. W. K., Hansen, T., Mayer, I., Skjæraasen, J. E., Glover, K. A., Sambraus, F., & Fjelldal, P. G. (2014). The effect of triploidy on vaccine side-effects in Atlantic salmon. *Aquaculture*, 433, 481–490.
- Gill, C. D., & Fisk, D. M. (1966). Vertebral abnormalities in sockeye, pink and chum salmon. *Transaction of the American Fisheries Society*, 95, 177–182.
- Gonzalez, E. B., & de Boer, F. (2017). The development of the Norwegian wrasse fishery and the use of wrasses as cleaner fish in the salmon aquaculture industry. *Fisheries Science*, 83, 661–670.
- Grini, A., Hansen, T., Berg, A., Wargelius, A., & Fjelldal, P. G. (2011). The effect of water temperature on vertebral deformities and vaccine induced abdominal lesions in Atlantic salmon (*Salmo salar L.*). *Journal of Fish Diseases*, 34, 531–546.
- Hamilton, S. J., Mehrle, P. M., Mayer, F. L., & Jones, J. R. (1981). Method to evaluate mechanical properties of bone in fish. *Transactions of the American Fisheries Society*, 110, 708–717.
- Hansen, T., Fjelldal, P. G., Yurtseva, A., & Berg, A. (2010). A possible relation between growth and number of deformed vertebrae in Atlantic salmon (Salmo salar L.). Journal of Applied Ichthyology, 26, 355–359.
- Hvas, M., Folkedal, O., Imsland, A., & Oppedal, F. (2018). Metabolic rates, swimming capabilities, thermal niche and stress response of the lumpfish, *Cyclopterus lumpus*. *Biology Open*, 7(9), bio036079.
- Imsland, A. K., Reynolds, P., Eliassen, G., Hangstad, T. A., Foss, A., Vikingstad, E., & Elvegard, T. A. (2014a). The use of lumpfish (*Cyclopterus lumpus L*) to control sea lice (*Lepeophtheirus salmonis* Kroyer) infestations in intensively farmed Atlantic salmon (*Salmo salar* L). Aquaculture, 424, 18–23.
- Imsland, A. K., Reynolds, P., Eliassen, G., Hangstad, T. A., Nytro, A. V., Foss, A., ... Elvegard, T. A. (2014b). Notes on the behaviour of lumpfish in sea pens with and without Atlantic salmon present. *Journal of Ethol*ogy, 32, 117–122.
- Imsland, A. K. D., Hanssen, A., Nytro, A. V., Reynolds, P., Jonassen, T. M., Hangstad, T. A., ... Mikalsen, B. (2018a). It works! Lumpfish can significantly lower sea lice infestation in large-scale salmon farming. *Biology Open*, 7, UNSP bio036301.
- Imsland, A. K., Reynolds, P., Hangstad, T. A., Jonsdottir, O. D. B., Noble, T., Wilson, M., ... Mikalsen, B. (2018b). Feeding behaviour and growth of lumpfish (*Cyclopterus lumpus* L.) fed with feed blocks. *Aquaculture Research*, 49, 2006–2012.
- Imsland, A. K. D., Reynolds, P., Jonassen, T. M., Hangstad, T. A., Elvegard, T. A., Urskog, T. C., & Mikalsen, B. (2018c). Effects of three commercial diets on growth, cataract development and histopathology of lumpfish (*Cyclopterus lumpus* L.). Aquaculture Research, 49, 3131–3141.
- Jawad, L. A. (2013). Hyperostosis in three fish species collected from the sea of Oman. The Anatomical Record, 296, 1145–1147.
- Jawad, L. A., Hansen, T. J., Meier, S., Skjæraasen, J. E., & Fjelldal, P. G. (2018). Vertebral column deformity in adult wild haddock (*Melanogrammus aeglefinus*). Journal of Fish Diseases, 41, 1909–1915.
- Jorgensen, E. H., Haatuft, A., Puvanendran, V., & Mortensen, A. (2017). Effects of reduced water exchange rate and oxygen saturation on growth and stress indicators of juvenile lumpfish (*Cyclopterus lumpus* L.) in aquaculture. *Aquaculture*, 474, 26–33.
- Korschelt, E. (1940). Uber Besonderheiten im Aufbau des Knochenfischskeletts. Zeitschrift für Wissenschaftliche Zoologie, 152, 507–546.
- Lall, S. P., & Lewis-McCrea, L. M. (2007). Role of nutrients in skeletal metabolism and pathology in fish an overview. *Aquaculture*, 267, 3–19.

- Leclercq, E., Davie, A., & Migaud, H. (2014). Delousing efficiency of farmed ballan wrasse (*Labrus bergylta*) against *Lepeophtheirus salmonis* infecting Atlantic salmon (*Salmo salar*) post-smolts. *Pest Management Science*, 70, 1274–1282.
- Leclercq, E., Zerafa, B., Brooker, A. J., Davie, A., & Migaud, H. (2018). Application of passive-acoustic telemetry to explore the behaviour of ballan wrasse (*Labrus bergylta*) and lumpfish (*Cyclopterus lumpus*) in commercial Scottish salmon sea-pens. *Aquaculture*, 495, 1–12.
- Liu, Y., & Bjelland, H. (2014). Estimating costs of sea lice control strategy in Norway. Preventive Veterinary Medicine, 117, 469–477.
- McDonnell, L. K., Hume, P. A., & Nolte, V. (2011). Rib stress fractures among rowers definition, epidemiology, mechanisms, risk factors and effectiveness of injury prevention strategies. *Sports Medicine*, 41, 883–901.
- Norwegian Directorate of Fisheries. (2018). Cleanerfish (Lumpfish and Wrasse). Retrieved from https://www.fiskeridir.no/English/ Aquaculture/Statistics/Cleanerfish-Lumpfish-and-Wrasse
- Nursall, J. R. (1958). The caudal fin as a hydrofoil. Evolution, 12, 116-120.
- Overton, K., Dempster, T., Oppedal, F., Kristiansen, T., Gismervik, K., & Stien, L. (2019). Salmon lice treatments and salmon mortality in Norwegian aquaculture: a review. *Reviews in Aquaculture*, 11, 1398– 1417.
- Piccinetti, C. C., Grasso, L., Maradonna, F., Radaelli, G., Ballarin, C., Chemello, G., ... Olivotto, I. (2017). Growth and stress factors in ballan wrasse (*Labrus bergylta*) larval development. *Aquaculture Research*, 48, 2567–2580.
- Powell, M. D., Jones, M. A., & Lijalad, M. (2009). Effects of skeletal deformities on swimming performance and recovery from exhaustive exercise in triploid Atlantic salmon. *Diseases of Aquatic Organisms*, 85, 59–66.
- Powell, A., Treasurer, J. W., Pooley, C. L., Keay, A. J., Lloyd, R., Imsland, A. K., & de Leaniz, C. G. (2018). Use of lumpfish for sea-lice control in salmon farming: challenges and opportunities. *Reviews in Aquaculture*, 10, 683–702.
- Proffer, D. S., Patton, J. J., & Jackson, D. W. (1991). Nonunion of a first rib fracture in a gymnast. *The American Journal of Sports Medicine*, 19, 198–201.
- Ruane, N. M., Swords, D., Morrissey, T., Geary, M., Hickey, C., Collins, E. M., ... Swords, F. (2018). Isolation of salmonid alphavirus subtype 6 from wild-caught ballan wrasse, *Labrus bergylta* (Ascanius). *Journal of Fish Diseases*, 41, 1643–1651.
- Sambraus, F., Glover, K. A., Hansen, T., Fraser, T. W. K., Solberg, M. F., & Fjelldal, P. G. (2014). Vertebra deformities in wild Atlantic salmon caught in the Figgjo River, Southwest Norway. *Journal of Applied Ichthyol*ogy, 30, 777–782.
- Skiftesvik, A. B., Bjelland, R. M., Durif, C. M. F., Johansen, I. S., & Browman, H. I. (2013). Delousing of Atlantic salmon (*Salmo salar*) by cultured vs. wild ballan wrasse (*Labrus bergylta*). *Aquaculture*, 402, 113–118.
- Smith-Vaniz, W. F., Kaufman, L. S., & Glowacki, J. (1995). Species-specific patterns of hyperostosis in marine teleost fishes. *Marine Biology*, 121, 573–580.
- Smith-Vaniz, W. F., & Carpenter, E. C. (2007). Review of the crevalle jacks, *Caranx hippos* complex (Teleostei: Carangidae), with a description of a new species from West Africa. *Fishery Bulletin*, 105, 207–233.
- Stien, L. H., Lind, M. B., Oppedal, F., Wright, D. W., & Seternes, T. (2018). Skirts on salmon production cages reduced salmon lice infestations without affecting fish welfare. *Aquaculture*, 490, 281–287.
- Sugiura, S. H., Hardy, R. W., & Roberts, R. J. (2004). The pathology of phosphorus deficiency in fish – a review. *Journal of Fish Diseases*, 27, 255–265.
- Suh, J. T., Park, B. G., & Yoo, C. I. (2001). Hypertrophic non-union of the first rib causing thoracic outlet syndrome: a case report. *Journal of Korean Medical Science*, 16, 673–676.

- Treasurer, J. W. (2002). A review of potential pathogens of sea lice and the application of cleaner fish in biological control. *Pest Management Science*, *58*, 546–558.
- Treasurer, J. W. (2012). Diseases of north European wrasse (Labridae) and possible interactions with cohabited farmed salmon, *Salmo salar* L. *Journal of Fish Diseases*, 35, 555–562.
- Tyler, J. C., Johnson, J. D., Jawad, L., & Brothers, E. B. (2014). A developmentally "tail-less" adult cowfish, *Lactoria cornuta*, from Oman (Ostraciidae, Tetraodontiformes). *Proceedings of the Biological Society* of Washington, 127, 311–322.
- Witten, P. E., Gil-Martens, L., Hall, B. K., Huysseune, A., & Obach, A. (2005). Compressed vertebrae in Atlantic salmon Salmo salar: evidence for metaplastic chondrogenesis as a skeletogenic response late in ontogeny. Diseases of Aquatic Organisms, 64, 237–246.
- Witten, P. E., Obach, A., Huysseune, A., & Baeverfjord, G. (2006). Vertebrae fusion in Atlantic salmon (*Salmo salar*): development, aggravation and pathways of containment. *Aquaculture*, 258, 164–172.
- Witten, P. E., Gil-Martens, L., Huysseune, A., Takle, H., & Hjelde, K. (2009). Towards a classification and an understanding of developmental

relationships of vertebral body malformations in Atlantic salmon (Salmo salar L.). Aquaculture, 295, 6-14.

- Wunder, W. (1971). Body deformities in cod (Gadus morrhua) caused by spinal fore shortening. Helgolander Wissenschaftliche Meeresuntersuchugen, 22, 201–212.
- Yuen, J. W., Dempster, T., Oppedal, F., & Hvas, M. (2019). Physiological performance of ballan wrasse (*Labrus bergylta*) at different temperatures and its implication for cleaner fish usage in salmon aquaculture. *Biological Control*, in press, 135, 117–123.

How to cite this article: Fjelldal PG, Madaro A, Hvas M, Stien LH, Oppedal F, Fraser TW. Skeletal deformities in wild and farmed cleaner fish species used in Atlantic salmon *Salmo salar* aquaculture. *J Fish Biol*. 2020;1–10. <u>https://doi.org/10.</u> <u>1111/jfb.14337</u>